Case Report



Primary Paraganglioma of the Pancreas: Review of Literature and a Case Report

Baha ZENGEL¹, Ahmet ALACACIOGLU^{a2}, Ayse YAGCI³, Hakan POSTACI³, Ibrahim ERDINC⁴, Alp OZGUZER³, Ali Galip DENECLI¹

¹Izmir Research and Training Hospital, Clinic of I.General Surgery, IZMIR, Turkey
²Izmir Research and Training Hospital, Clinic of Internal Medicine, IZMIR, Turkey
³Izmir Research and Training Hospital, Pathology, IZMIR, Turkey
⁴Izmir Research and Training Hospital, Cardiovascular Surgery, IZMIR, Turkey

ABSTRACT

Extra-adrenal paragangliomas are very rare tumors which arises from the extra-adrenal chromaffin cells. Pancreatic paraganglioma is extremely rare tumor. It grows slowly, so radical resection is recommended to achive curability with good prognosis. In this report, we present a 51 year old woman patient with pancreatic paraganglioma which was completely removed by surgery and review all previously reported cases.

Key words: Paraganglioma, pancreas, surgery

ÖZET

Primer Pankreas Paraganlioması: Vaka Sunumu ve Literatür İncelemesi

Adrenal bezi dışında yer alan paragangiomalar, adrenal dışı kromafin hücrelerden köken alan nadir görülen tümörlerdir. Pankreatik paragangliomalar ise daha nadir görülen tümörlerdir. Bu tümörler yavaş büyüme özelliğine sahiptirler ve radikal cerrahi rezeksiyon iyi prognoz için önerilen küratif tedavi yöntemidir. Bu vaka sunumunda 51 yaşında pankreatik paraganglioma tanılı cerrahi uygulanan hasta literatür eşliğinde tartışılacaktır.

Anahtar Sözcükler: Paraganglioma, pankreas, cerrahi

Extra-adrenal paragangliomas are very rare tumors which arise from the extra-adrenal chromaffin cells. Pancreatic paraganglioma is extremely rare tumor This tumor is encountered only as case reports. In this report, we present a case of paraganglioma of pancreas which was completely removed by surgery and review all previously reported cases.

CASE REPORT

A 51-year-old woman was admitted to the hospital with epigastric pain in December 2006. There was no palpable abdominal mass in the physical examination and laboratory data on admission were within normal limits including tumor markers. Abdominal ultrasound showed a mass in pancreas and gallstones. The tumor was identified as a 4,5x4 cm low intensity mass on T1-weighted and high intensity on T2-weighted upper abdominal magnetic resonance images (MRI) (Figure1). Her thorax and abdominal computerized tomography (CT) as well as bone scintigraphy scan showed no

abnormalities in other organs. She was accepted as having operable pancreatic cancer. At laparotomy, the tumor was observed on the anterior of the corpus of the pancreas. It was elastic, tense and capsulated. The tumor was resected with ligation of multiple arterial and venous branches in January 2007

Pathologically, the tumor was identified as being a paraganglioma. It was 5.0x3.5x3.0 cm in diameter, fleshy, reddish brown and surrounded by thick capsule. Microscopically, the tumor showed the classical zellballen pattern and irregular anastomozing sheets around a delicate vasculature (Figure 2). The cells have an abondant homogenous or finely granular cytoplasm that can be eosinophilic. The nuclei were round to oval and showed atypia with rare mitotic figures. Immunohistochemical staining was positive for neuron specific enolase (NSE), synaptophysin, S-100 protein and choromagranin (Figure 3). They were negative EMA, CEA, CK7, CD117, CD31, CD34, F VIII, CD10 and P53.

^a Corresponding Adress: Dr. Ahmet ALACACIOGLU, Izmir Research and Training Hospital, Clinic of Internal Medicine, Bozyaka / IZMIR, Turkey Tel: +90 232 2505050-4281 e-mail: dralaca2000@yahoo.com

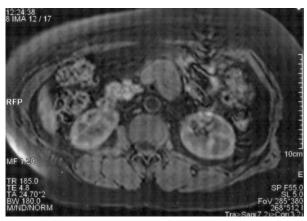

Figure 1. Sagittal and axial magnetic resonance images of the lumbar spine showing L3-L4 intervertebral spondilodiscitis in 1999.

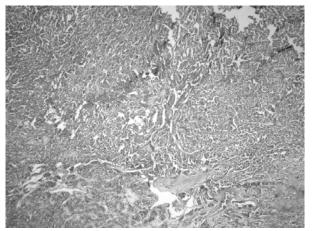

Figure 2. Anterior-posterior radiograph of the lumbar spine showing bilateral symmetric sacroiliitis.

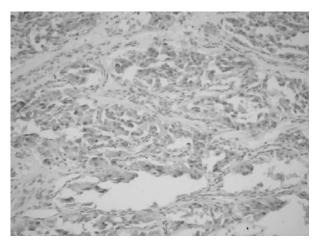

Figure 3. Sagittal and axial magnetic resonance images of the lumbar spine showing L3-L4 intervertebral spondilodiscitis in 2002.

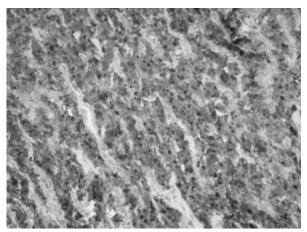

Figure 4. Computerized Tomography images of the sacroiliac joints showing bilateral symmetric sacroiliitis.

DISCUSSION

Paragangliomas are rare neuroendocrine tumors, which arise from the extra-adrenal chromaffin cells. They are found in the tissues such as the adrenal medulla, carotid and aortic body, organs of Zuckerkandl, and paraganglia of the sympathetic and parasympathetic neurons. They represent 10-18% of all chromaffin tissue related tumors. The head, neck, and retroperitoneum are the most common sites for paragangliomas. Other less common locations for abdominal paragangliomas include the gallbladder, urinary bladder, prostate, spermatic cord, uterus and duedonum (1, 2).

Histologically, all paragangliomas present a similar apperance regardless of their site of origin. They consist of clusters of cells separated by a highly vascular, reticular network forming the characteristic zellballen pattern. The malignant potential of these tumors cannot be determined from their histological appearance (3, 4).

Paraganglioma of the pancreas is also rare and only 14 patients including our case have been reported up to now (1, 3, 5-12) (Table 1). Eight cases were considered to be benign from pathological and clinical findings, while the frequency of malignant paragangliomas of the retroperitoneum ranged between 20% and 42% (3, 10, 13). The mean age of these 14 cases was 63 years. the male to female ratio was 0,75/1. In the nine patients, the tumor was located in the head of the pancreas. In the three cases, tumors were located in the corpus of pancreas and in the one, it was located in the tail of pancreas. In our case, tumor was located in the corpus of pancreas.

Paraganglioma, like other benign tumors, usually does not present any symptoms (espacially nonfunctional tumors) and is often found incidentally (11), In ous case, presented epigastric pain. In functional tumors, urinary catecholamines are elevated, usually with predominance of norepinephrine (1, 6). Abdominal ultrasonography and CT scan generally demonstrate a well defined mass. Paragangliomas are characterized by highly vascular and well-enhanced tumors with a cystic area in CT scan (3).

The main therapy is surgical resection. In general, the resection of paraganglioma of the pancreas is technically difficult due to the anatomical complexity around the

pancreas and the possibility of sudden catecholamine release during the operation (10). In our case, tumor was resected. The local resection was performed in 9 of the 14 patients in the literature. Pancreatectomy was the another resection procedure used in 4 of the 14 patients. All of these patients showed equally good outcome after surgery. Our case is still in complete remission also.

REFERENCES

- Tsukada A, Ishizaki Y, Nobukawa B, Kawasaki S. Paraganglioma of the pancreas A case report and review of literature. Pancreas 2008; 36: 214-216.
- Erikson D, Kudva YC, Ebesold MJ, et al. Benign paragangliomas: clinical presentation and treatment outcomes in 236 patients. J Clin Endocrinol Metab 2001; 86: 5210-5216.
- Parithivel VS, Niazi M, Malhotra AK, et al. Paraganglioma of the pancreas: literature review and case report. Dig Dis Sci 2000; 45: 438-441.
- Rosai J. Adrenal and other paraganglia. In Ackerman's Surgical Pathology. 9th edition, Mosby 2004, pp1115-1147.
- Goodof II, Lischer CE, Louis S. Tumor of the carotid body and the pancreas. Arch Pathol 1943; 35: 906-911.
- Bartley O, Ekdahl PH, Hulten L. Paraganglioma simulating pancreatic cyst. Report of two cases. Acta Chir Scand 1966; 132: 289-297.
- Cope C, Greenberg SH, Vidal JJ, Cohen EA. Nonfunctioning nonchromaffin paraganglioma of the pancreas. Arch Surg 1974; 109: 440-442.

- Zamir O, Amir G, Lemau O, Ne'eman Z, Nissan S. Nonfunctional paraganglioma of the pancreas. Am J Gastroenterol 1984; 79: 761-763.
- Malthouse SR, Robinson L, Rankin SC. Ultrasonic and computed tomographic appearances of paraganglioma simulating a pancreatic mass. Clin Radiol 1992; 45: 271-272.
- Fujino Y, Nagata Y, Ogino K, et al. Nonfunctional paraganglioma of the pancreas: report of a case. Surg Today. 1998; 28: 209-212.
- Ohkawara T, Naruse H, Takeda H, Asaka M. Primary paraganglioma of the head of pancreas: contribution of combinatorial image analyses to the diagnosis of disease. Intern Med 2005; 44: 1195-1196.
- Howard JM, Jordan JL, Reber HA. Surgical disease of the pancreas. Philadelphia, Lea and Febiger, 1987.
- Lack EE, Cubilla AL, Woodruff JM, Lieberman PH. Extraadrenal paragangliomas of the retroperitoneum: A clinicopathologic study of 12 tumors. Am J Surg Pathol 1980; 4: 109-120.

Kabul Tarihi: 01.01.2010